05. Inflammatory Bowel Disease

Author: Laurence Bailen

Professor @Tufts University School of Medicine

Published 2014

SignIn

QuizOver.com is an intuitive and powerful online quiz creator. learn more

Join QuizOver.com



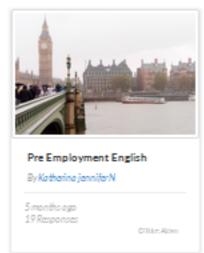

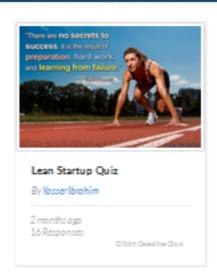

Powered by QuizOver.com

The Leading Online Quiz & Exam Creator

Create, Share and Discover Quizzes & Exams

http://www.quizover.com

Disclaimer

All services and content of QuizOver.com are provided under QuizOver.com terms of use on an "as is" basis, without warranty of any kind, either expressed or implied, including, without limitation, warranties that the provided services and content are free of defects, merchantable, fit for a particular purpose or non-infringing.

The entire risk as to the quality and performance of the provided services and content is with you.

In no event shall QuizOver.com be liable for any damages whatsoever arising out of or in connection with the use or performance of the services.

Should any provided services and content prove defective in any respect, you (not the initial developer, author or any other contributor) assume the cost of any necessary servicing, repair or correction.

This disclaimer of warranty constitutes an essential part of these "terms of use".

No use of any services and content of QuizOver.com is authorized hereunder except under this disclaimer.

The detailed and up to date "terms of use" of QuizOver.com can be found under:

http://www.QuizOver.com/public/termsOfUse.xhtml

eBook Content License

Laurence Scott Bailen, Tamsin Knox, Paul Abourjaily, Fredric D. Gordon, Marshall Kaplan, Andrew G. Plaut. PPY 222 Gastrointestinal Pathophysiology, Spring 2007. (Tufts University OpenCourseWare), http://ocw.tufts.edu/Course/47 (Accessed 3 May, 2014). License: Creative Commons BY-NC-SA

Creative Commons License

Attribution-NonCommercial-ShareAlike 3.0 Unported (CC BY-NC-SA 3.0)

http://creativecommons.org/licenses/by-nc-sa/3.0/

You are free to:

Share: copy and redistribute the material in any medium or format

Adapt: remix, transform, and build upon the material

The licensor cannot revoke these freedoms as long as you follow the license terms.

Under the following terms:

Attribution: You must give appropriate credit, provide a link to the license, and indicate if changes were made. You may do so in any reasonable manner, but not in any way that suggests the licensor endorses you or your use.

NonCommercial: You may not use the material for commercial purposes.

ShareAlike: If you remix, transform, or build upon the material, you must distribute your contributions under the same license as the original.

No additional restrictions: You may not apply legal terms or technological measures that legally restrict others from doing anything the license permits.

Table of Contents Quiz Permalink: http://www.quizover.com/question/05-inflammatory-bowel-disease-by-dr-laurence-bailen-tufts-university Author Profile: http://www.quizover.com/user/profile/laurence.bailen 1. 05. Inflammatory Bowel Disease

. Chapter: 05. Inflammatory Bowel Disease	
. 05. Inflammatory Bowel Disease Questions	
) Powered by QuizOver.com - http://www.quizover.com uizOver.com is the leading online quiz & exam creator	

4.1.1. Inflammatory bowel disease (IBD) is comprised of two major disorder...

Author: Laurence Bailen

Inflammatory bowel disease (IBD) is comprised of two major disorders: ulcerative colitis and Crohn's disease.

Which of the following best describes the current theory of the pathogenesis of inflammatory bowel disease?

Please choose all the answers that apply:

- A mutation in the NOD2/CARD15 gene leads to an altered immune response to bacteria leading to intestinal inflammation.
- Toxic effects of nicotine in cigarette smoke cause intestinal inflammation.
- Infection with mycobacterium paratuberculosis causes intestinal inflammation.
- Combination of genetic susceptibility, environmental exposures including infections, and a dysregulated immune response leads to intestinal inflammation.
- · Circulating autoantibodies lead to intestinal inflammation.

Check the answer of this question online at QuizOver.com:

Question: Inflammatory bowel disease IBD is comprised by Dr. Laurence Bailen

Flashcards:

http://www.quizover.com/flashcards/inflammatory-bowel-disease-ibd-is-comprised-by-dr-laurence-bailen?pdf=3044

Interactive Question:

http://www.quizover.com/question/inflammatory-bowel-disease-ibd-is-comprised-by-dr-laurence-bailen?pdf=3044

4.1.2. A 32 year-old man has Crohn's disease involving the ileum and colon...

Author: Laurence Bailen

A 32 year-old man has Crohn's disease involving the ileum and colon. When he was first diagnosed he had ocular discomfort and was diagnosed with uveitis. Several years later he developed back pain due to sacroileitis and a rash consistent with pyoderma gangrenosum. He has had intermittent bouts of right knee inflammation consistent with arthritis. Recently, abnormal liver function tests were noted and a diagnosis of primary sclerosing cholangitis is being entertained.

Of the all the extraintestinal manifestations of Crohn's disease, which of the following will most likely be related to the activity of the intestinal disease?

Please choose all the answers that apply:

- Sacroileitis
- Peripheral arthritis
- Uveitis
- Primary sclerosing cholangitis
- Pyoderma gangrenosum

Check the answer of this question online at QuizOver.com:

Question: A 32 year-old man has Crohn s disease involving by Dr. Laurence Bailen

Flashcards:

http://www.quizover.com/flashcards/a-32-year-old-man-has-crohn-s-disease-involving-by-dr-laurence-bailen?pdf=3044

Interactive Question:

http://www.quizover.com/question/a-32-year-old-man-has-crohn-s-disease-involving-by-dr-laurence-bailen?pdf=3044

4.1.3. A 22 year-old woman comes to the emergency room with crampy left lo...

Author: Laurence Bailen

A 22 year-old woman comes to the emergency room with crampy left lower quadrant abdominal pain, 10-12 small volume bloody bowel movements daily with urgency to move her bowels, and a 5 lb weight loss in the past 2 weeks. She has a low grade temperature and a mildly tender abdomen on physical exam. She has a colonoscopy which shows pinpoint ulcerations and friable mucosa throughout the entire colon in a continuous distribution. Biopsies are taken from the colon. Multiple stool cultures are all negative.

Which of the following would you most likely find in this patient?

Please choose all the answers that apply:

- Anti-saccharomyces cerevisiae antibodies (ASCA)
- Granulomas on histologic analysis
- Fstulae seen on a barium enema
- Peri-nuclear anti-neutrophil cytoplasmic antibodies (P-ANCA)
- Strictures seen on a barium small bowel x-ray

Check the answer of this question online at QuizOver.com:

Question: A 22 year-old woman comes to the emergency by Dr. Laurence Bailen

Flashcards:

http://www.quizover.com/flashcards/a-22-year-old-woman-comes-to-the-emergency-by-dr-laurence-bailen?pdf=3044

Interactive Question:

http://www.quizover.com/question/a-22-year-old-woman-comes-to-the-emergency-by-dr-laurence-bailen?pdf=3044